

# Clinical assessment of the musculoskeletal system:

a guide for medical students and healthcare professionals

# **Contents**

Foreword		3
Acknowledge List of abbrevi		4
Introducti	on to musculoskeletal assessment	5
The musci	uloskeletal history	5
– Current sym	•	7
<ul> <li>Evolution of</li> </ul>	the problem: is it acute or chronic?	9
	t of other systems	9
	e condition on the patient	9
– Screening q	uestions for musculoskeletal disorders	10
The musci	uloskeletal examination	11
– Screening ex	xamination for musculoskeletal disorders ('GALS')	11
– Gait		11
– Arms		11
– Legs		13
– Spine		13
	the findings from the screening examination	13
_	a regional examination of the musculoskeletal system ('REMS')	14
	on of the hand and wrist	16
	on of the elbow	18
	on of the shoulder	18
	on of the hip	19
	on of the knee on of the foot and ankle	20 22
	on of the root and ankie on of the spine	22
	the findings from the regional examination	24
Investigat		25
	pones and joints	25
- Blood tests	d and bush	26
– Synovial flui	a analysis	26
Conclusio	n	26
– Appendix 1:	Revision checklists	27
– Appendix 2:	The core set of regional musculoskeletal examination skills appropriate for a medical student at the point of qualification	31
– Bibliography	/	32

Arthritis Research UK Copeman House, St Mary's Court St Mary's Gate, Chesterfield Derbyshire S41 7TD

Registered Charity England and Wales No. 207711, Scotland No. SC041156

© Arthritis Research UK 2011 All rights reserved This edition published April 2011 ISBN 978 1 901815 17 7

#### **Foreword**

Arthritis Research UK is delighted to offer this updated version of the guide to clinical assessment of patients with musculoskeletal disorders. The guide should prove an invaluable aid to medical, nursing and allied healthcare professional students.

The guide has evolved from an idea developed by Professor Paul Dieppe while a hostage in Kuwait in 1990. From its inception, the guide included the 'GALS' musculoskeletal screening examination, developed by Professor Dieppe and Professor Mike Doherty in the early 1990s. The GALS, firstly, has proved an excellent method of identifying patients with potential neuromuscular disorders, and secondly, has been an invaluable vehicle in drawing to the attention of healthcare students the importance of identifying patients with musculoskeletal problems. It is now included in many OSCE examinations.

The next iteration of the guide included the innovative work of Dr David Coady and colleagues, highlighting, in the regional examination of the musculoskeletal system ('REMS'), core techniques of musculoskeletal assessment, as identified in a robust study of a wide spectrum of clinicians across the UK. This guide also included a DVD demonstrating the examination techniques.

In the latest version, Drs Coady and Mark Lillicrap have made refinements to the previous guide in the light of feedback and experience, but have also included a re-structuring to reflect more closely the sequence of events in clinical practice.

We hope the guide will facilitate confidence and competence in assessing people with musculoskeletal problems – a key activity in ensuring effective care of this very large group of patients.

Professor Andrew Hassell Chairman Education Strategy Committee 2005–2011

# Acknowledgements

We remain indebted, in particular, to Professor Paul Dieppe – his earlier version of this handbook has been widely referred to by medical students in the UK since 1991 and his text remains influential in this new edition.

# **Caution regarding infection control**

The photographs and videos used in this handbook were produced before the introduction of current UK guidelines on infection control ('bare below the elbows' guidelines). Before examining a patient, and in any clinical situation, wrist watches and wrist jewellery should be removed, sleeves should be rolled up above the elbow, ties should be tucked in or removed, and appropriate hand hygiene should be undertaken.

## List of abbreviations used

CMC(J) CT	carpometacarpal (joint) computerized tomography	MRI MTP(J)	magnetic resonance imaging metatarsophalangeal (joint)
DEXA	dual-energy x-ray absorptiometry	NSAID	non-steroidal anti-inflammatory drug
DIP(J)	distal interphalangeal (joint)	OA	osteoarthritis
ESR	erythrocyte sedimentation	PIP(J)	proximal interphalangeal (joint)
	rate	RA	rheumatoid arthritis
GALS	gait, arms, legs and spine	REMS	regional examination of the
MCP(J)	metacarpophalangeal (joint)		musculoskeletal system

# Paediatric screening examination for musculoskeletal disorders (pGALS) and regional examination (pREMS)



pGALS is a simple, quick and effective way to screen the musculoskeletal system in school-aged children. Developed from the adult GALS screening examination, pGALS takes just a few minutes to perform. The amendments to the adult GALS are all simple manoeuvres that are commonly used in clinical practice by doctors and therapists experienced in the assessment of children.

Further details, including a video of the pGALS examination can be found at the Arthritis Research UK website: http://www.arthritisresearchuk.org/health-professionals-and-students/video-resources/pgals.aspx

A paediatric version of adult REMS, called pREMS has also been developed\* and educational resources are in production.

\* Foster HE, Kay LJ, May CR, Rapley TR. Pediatric regional examination of the musculoskeletal system: a practice- and consensus-based approach. Arthritis Care & Research 2011;63(11):1503-1510

# Introduction to musculoskeletal assessment

Musculoskeletal disorders are the commonest cause of disability in the UK. Each year 15 per cent of patients on a general practitioner's list will consult their doctor with a locomotor problem, and such conditions form 20–25 per cent of a GP's workload. About 30 per cent of those with any physical disability, and 60 per cent of those with a severe disability, have a musculoskeletal disorder as the primary cause of their problems.

Clinical skills – i.e. competent history taking and examination – are the key to making an accurate diagnosis and assessment of a patient complaining of joint problems. This booklet aims to outline the methods you might use. It is not intended to replace clinical teaching and experience but to be used as an aid to learning.

'Arthritis' is a term that is frequently used to describe any joint disorder (and not infrequently any musculoskeletal problem). It could be argued that the term 'arthritis' should be used to describe inflammatory disorders of the joint whilst 'arthropathy' should be used to describe non-inflammatory disorders. Other musculoskeletal problems should similarly be described according to their anatomical site (e.g. muscle or tendon) and whether they are of inflammatory or noninflammatory aetiology. However, the term 'arthritis' is in such widespread general use to describe any disorder of the joint that, for the purpose of this guide, it will be used in that sense.

There are over 200 different types of 'arthritis' (both inflammatory and

non-inflammatory) and, in general, it is not necessary for a practising clinician to know about all of these. A more realistic approach is to adopt a classification scheme, and to learn how to place patients' problems within this classification, using information gained through a full history and examination (as described in detail in the sections which follow).

The five key questions which need to be answered are:

- Does the problem arise from the joint, tendon or muscle?
- · Is the condition acute or chronic?
- Is the condition inflammatory or non-inflammatory?
- What is the pattern of affected areas/ joints?
- What is the impact of the condition on the patient's life?

The answers to these questions should enable you to produce a succinct summary of the patient's condition. An example of a patient summary produced using this method might be:

'This patient has a chronic symmetrical inflammatory polyarthritis, mainly affecting the small joints of the hands and feet, which is causing pain, difficulty with dressing and hygiene, and is limiting her mobility.'

This would result in the patient being placed as indicated on the classification tree (see Figure 1).

# The musculoskeletal history

History taking is one of the most important skills for any doctor or practitioner to

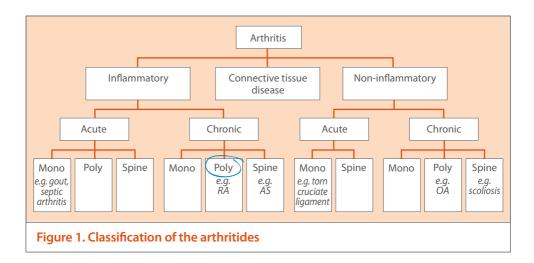

acquire and this can only be achieved through regular practice.

This handbook is primarily concerned with problems arising from the joints – that is from the articular and periarticular structures. (These structures are shown in Figure 2, while Figure 3 represents diagrammatically the changes which occur in the two main types of arthritis.) However, it is clearly important to

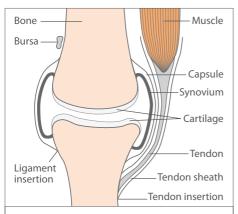

Figure 2. Cross-sectional diagram of a synovial joint and its periarticular structures

identify those cases where pain may appear to arise from the joint but is in fact referred pain – for example, where the patient describes pain in the left shoulder, which might in fact be referred pain from the diaphragm, the neck, or perhaps ischaemic cardiac pain. In cases where examination reveals no abnormalities in the joint, other clues will be obtained by taking a full history.

Assuming the patient's problems do arise from the joint(s), the aims of the history will be to differentiate between inflammatory and degenerative/mechanical problems, to identify patterns that may help with the diagnosis, and to assess the impact of the problem upon the patient. There are four important areas which need to be covered when taking a musculoskeletal history:

- the current symptoms
- the evolution of the problem (is it acute or chronic?)
- the involvement of other systems
- the impact of the disease on the person's life.

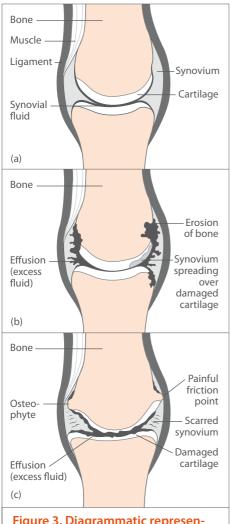

Figure 3. Diagrammatic representation of the two main types of arthritis: (a) a normal joint; (b) a joint affected by rheumatoid arthritis; (c) a joint affected by osteoarthritis

The assessment of these four areas is discussed in the sections which follow.

# **Current symptoms**

The main symptoms of musculoskeletal conditions are **pain**, **stiffness** and **joint** 

swelling affecting one or more joints. Assessment of the patient's current symptoms may allow differentiation to be made between inflammatory and non-inflammatory conditions. Inflammatory joint conditions are frequently associated with prolonged early morning stiffness that eases with activity, whilst non-inflammatory conditions are associated with pain more than stiffness, and the symptoms are usually exacerbated by activity.

#### **Pain**

As with all pain, it is important to record the site, character, radiation, and aggravating and relieving factors. Patients may localize their pain accurately to the affected joint, or they may feel it radiating from the joint or even into an adjacent joint. In the shoulder, for example, pain from the acromioclavicular joint is usually felt in that joint, whereas pain from the glenohumeral joint or rotator cuff is usually felt in the upper arm. Pain from the knee may be felt in the knee, but can sometimes be felt in the hip or the ankle. Pain due to irritation of a nerve will be felt in the distribution. of the nerve – as in sciatica, for example. The pain may localize to a structure near rather than in the joint – for example, the pain from tennis elbow will usually be felt on the outside of the elbow joint.

The character of the pain is sometimes helpful. Pain due to pressure on nerves often has a combination of numbness and tingling associated with it. However, the character of musculoskeletal pain can be very variable and is not always helpful in making a diagnosis.

Pain of a non-inflammatory origin is more directly related to use: the more you do the worse it gets. Pain caused by inflammation is often present at rest as well as on use, and tends to vary from day to day and from week to week in an unpredictable fashion. It flares up and then it settles down. Severe bone pain is often unremitting and persists through the night, disturbing the patient's sleep.

#### **Stiffness**

In general, inflammatory arthritis is associated with prolonged morning stiffness which is generalized and may last for several hours. The duration of the morning stiffness is a rough guide to the activity of the inflammation. Commonly, patients with inflammatory disease will also describe worse stiffness in the evening as part of a diurnal variation. With inflammatory diseases such as rheumatoid arthritis (RA), where joint destruction occurs over a prolonged period, the inflammatory component may eventually become less active and the patient may then only complain of brief stiffness in the morning. In contrast, osteoarthritis (OA) causes localized stiffness in the affected joints which is short-lasting (less than 30 minutes) but recurs after periods of inactivity. It is sometimes difficult for patients to distinguish between pain and stiffness, so your questions will need to be specific. It may help to remind the patient that stiffness means difficulty in moving the joint.

# Joint swelling

A history of joint swelling, especially if it is intermittent, is normally a good indication of an inflammatory disease process – but there are exceptions. Nodal osteoarthritis, for example, causes bony, hard and non-tender swelling in the proximal interphalangeal (PIP) and distal interphalangeal (DIP) joints of the fingers. Swelling of the knee is also less suggestive

of inflammatory disease as it can also occur with trauma and in OA. Ankle swelling is a common complaint, but this is more commonly due to oedema than to swelling of the joint.

# Pattern of joint involvement

The pattern of joint involvement is very helpful in defining the type of arthritis, as different patterns are associated with different diseases. Common patterns of joint involvement include:

Monoarticular – only one joint affected
Pauciarticular (or oligoarticular)
– less than four joints affected
Polyarticular – a number of joints affected
Axial – the spine is predominantly affected

As well as the **number of joints** affected, it is useful to consider whether the large or small joints are involved, and whether the pattern is symmetrical or asymmetrical. Rheumatoid arthritis, for example, is a polyarthritis (it affects lots of joints) which tends to be symmetrical (if it affects one joint it will affect the same joint on the other side), and if it affects one of a group of joints it will often affect them all, for example, the MCP joints. Note, however, that this describes established disease and early RA can affect any pattern of joints. Spondyloarthritides, such as psoriatic arthritis, are more likely to be asymmetrical and may be associated with inflammatory symptoms, such as early morning stiffness, involving the spine. Osteoarthritis tends to affect weight-bearing joints and the parts of the spine that move most (lumbar and cervical).

# **Evolution of the problem: is it acute or chronic?**

You will need to listen to the patient's history to find out:

- When did the symptoms start and how have they evolved? Was the onset sudden or gradual?
- Was the onset associated with a particular event, e.g. trauma or infection?
- Which treatments has the condition responded to?

The way in which symptoms evolve and respond to treatment can be an important guide in making a diagnosis. Gout, for example, is characterized by acute attacks – these often start in the middle of the night, become excruciatingly painful within a few hours, and respond well to non-steroidal anti-inflammatory drugs (NSAIDs).

Musculoskeletal symptoms lasting more than 6 weeks are generally described as chronic. Chronic diseases may start insidiously and may have a variable course with remissions and exacerbations influenced by therapy and other factors. It may be helpful to represent the chronology of a condition graphically (see Figure 4).

# **Involvement of other systems**

Inflammatory arthropathies often involve other systems including the skin, eyes, lungs and kidneys. In addition, patients with inflammatory disease often suffer from general symptoms such as malaise, weight loss, mild fevers and night sweats. Fatigue and depression are also common. Osteoarthritis in contrast is limited to the musculoskeletal system. A comprehensive history must include the usual screening

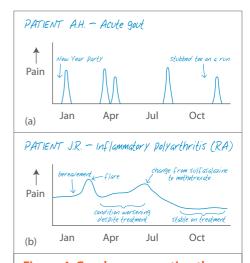

Figure 4. Graphs representing the chronology of a condition:
(a) for a patient with gout; (b) for a patient with rheumatoid arthritis

questions for all systems as well as specific enquiries relating to known complications of specific musculoskeletal disorders.

The presence of an arthritis does not exclude other diseases, and these other conditions may affect both the patient and their arthritis. A combination of two disabling diseases will be worse than either one alone, and the impact on the patient will therefore be greater. In addition, other conditions may be affected by the treatments prescribed for the arthritis – for example, the presence of liver disease may limit the use of disease-modifying drugs for inflammatory arthritis, because most of these drugs can upset the liver.

# Impact of the condition on the patient

Understanding the impact of the disease on the patient is crucial to negotiating a suitable management plan. Ask open

questions about functional problems and difficulty in doing things. It may be easiest to get the patient to describe a typical day, from getting out of bed to washing, dressing, toileting etc. Potentially sensitive areas, such as hygiene or sexual activity, should be approached with simple, direct, open questions. The impact of the disease on the patient's employment will be important.

A patient's needs and aspirations are an important part of the equation and will influence their ability to adapt to the condition. Questions concerning the things a person would like to do, but is currently unable to, may pinpoint key problems. Later negotiations with the patient on balancing the risks and benefits of an intervention will be greatly affected by the patient's priorities for treatment.

Medical students, doctors and practitioners should have an awareness of the relationship between **functional loss**, **limitation of activity**, and **restriction of participation**. Being unable to fully flex a finger (loss of function) might lead to difficulty, for example, with fastening buttons (activity) which might have a fairly minor impact on general life (participation). The same loss of function, however, might prevent a pianist from playing (activity) which, for a professional musician, might have a significant impact on his/her way of life (participation) (see Figure 5).

# Screening questions for musculoskeletal disorders

These screening questions should be incorporated into the routine systemic enquiry of every patient. The main symptoms arising from disorders of the mus-

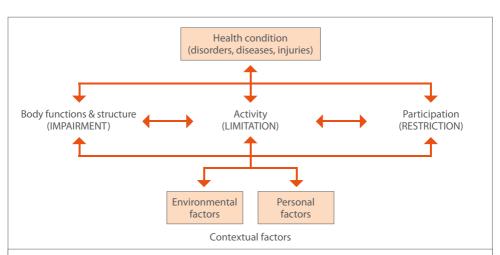

Figure 5. A model of disability – the relationship between loss of function, limitation of activity and restriction of participation. Based on the World Health Organization's International Classification of Functioning, Disability and Health. Disability and function are the result of the interactions between a health condition and contextual factors (environmental and personal factors).

culoskeletal system are **pain**, **stiffness**, **swelling**, and associated **functional problems**. The screening questions directly address these aspects:

- 'Do you have any pain or stiffness in your muscles, joints or back?'
- 'Can you dress yourself completely without any difficulty?'
- 'Can you walk up and down stairs without any difficulty?'

A patient who has no pain or stiffness, and no difficulty with dressing or with climbing stairs is unlikely to be suffering from any significant musculoskeletal disorder. If the patient does have pain or stiffness, or difficulty with either of these activities, then a more detailed history should be taken (as described above).

# The musculoskeletal examination

# Screening examination for musculoskeletal disorders ('GALS')

A brief screening examination, which takes 1–2 minutes, has been devised for use in routine clinical assessment. This has been shown to be highly sensitive in detecting significant abnormalities of the musculoskeletal system. It involves inspecting carefully for joint swelling and abnormal posture, as well as assessing the joints for normal movement.

This screening examination is known by the acronym 'GALS', which stands for **Gait**, **Arms**, **Legs** and **Spine**. The sequence in which these four elements are assessed can be varied – in practice, it is usually more convenient to complete the elements for which the patient is weight-

bearing before asking the patient to climb onto the couch (this is the approach adopted in the accompanying DVD).

pGALS (paediatric GALS) is a modification of 'GALS' for use in school-aged children (see page 4 for further details).

#### Gait

- Ask the patient to walk a few steps, turn and walk back. Observe the patient's gait for symmetry, smoothness and the ability to turn quickly.
- With the patient standing in the anatomical position, observe from behind, from the side, and from in front for: bulk and symmetry of the shoulder, gluteal, quadriceps and calf muscles; limb alignment; alignment of the spine; equal level of the iliac crests; ability to fully extend the elbows and knees; popliteal swelling; abnormalities in the feet such as an excessively high or low arch profile, clawing/retraction of the toes and/or presence of hallux valgus (see Figure 6).

#### Arms

- Ask the patient to put their hands behind their head. Assess shoulder abduction and external rotation, and elbow flexion (these are often the first movements to be affected by shoulder problems).
- With the patient's hands held out, palms down, fingers outstretched, observe the backs of the hands for joint swelling and deformity.
- Ask the patient to turn their hands over.
   Look at the palms for muscle bulk and for any visual signs of abnormality.
- Ask the patient to make a fist. Visually assess power grip, hand and wrist function, and range of movement in the fingers.
- Ask the patient to squeeze your fingers.
   Assess grip strength.

Figure 6. With the patient in the anatomical position, observe from behind, from the side, and from the front, checking for:	
Full elbow extension —	
Quadriceps bulk and symmetry	
Forefoot abnormalities —	
Shoulder muscle bulk and symmetry —	
Spinal alignment	
Gluteal muscle bulk and symmetry	
Popliteal swelling or abnormalities ————————————————————————————————————	
Calf muscle bulk and symmetry	
Hindfoot abnormalities	
Cervical lordosis	
Thoracic kyphosis —	
Lumbar lordosis —	
Knee flexion/hyperextension	

- Ask the patient to bring each finger in turn to meet the thumb. Assess fine precision pinch (this is important functionally).
- Gently squeeze across the metacarpophalangeal (MCP) joints to check for tenderness suggesting inflammatory joint disease. (Be sure to watch the patient's face for non-verbal signs of discomfort.)

#### Legs

- With the patient lying on the couch, assess full flexion and extension of both knees, feeling for crepitus.
- With the hip and knee flexed to 90°, holding the knee and ankle to guide the movement, assess internal rotation of each hip in flexion (this is often the first movement affected by hip problems).
- Perform a patellar tap to check for a knee effusion. Slide your hand down the thigh, pushing down over the suprapatellar pouch so that any effusion is forced behind the patella. When you reach the upper pole of the patella, keep your hand there and maintain pressure. Use two or three fingers of the other hand to push the patella down gently (see Figure 7). Does it bounce and 'tap'? This indicates the presence of an effusion.
- From the end of the couch, inspect the feet for swelling, deformity, and callosities on the soles.
- Squeeze across the matatarsophalangeal (MTP) joints to check for tenderness suggesting inflammatory joint disease. (Be sure to watch the patient's face for signs of discomfort.)

# Spine

 With the patient standing, inspect the spine from behind for evidence of scoliosis, and from the side for abnormal lordosis or kyphosis.

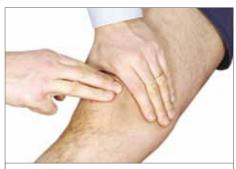

Figure 7. Patellar tap test. Slide your hand down the patient's thigh, compressing the suprapatellar pouch. This forces any effusion behind the patella. With two or three fingers of the other hand push the patella down gently. In a positive test the patella will bounce and tap.

- Ask the patient to tilt their head to each side, bringing the ear towards the shoulder. Assess lateral flexion of the neck (this is sensitive in the detection of early neck problems).
- Ask the patient to bend to touch their toes. This movement is important functionally (for dressing) but can be achieved relying on good hip flexion, so it is important to palpate for normal movement of the vertebrae. Assess lumbar spine flexion by placing two or three fingers on the lumbar vertebrae. Your fingers should move apart on flexion and back together on extension (see Figure 8).

# Recording the findings from the screening examination (GALS)

It is important to record both positive and negative findings in the notes. The presence or absence of changes – in appearance or movement – in the gait, arms, legs or spine should be noted in a grid. Figure 9(a) shows a normal result. If there are abnormalities, these should be recorded with a cross, and a note should

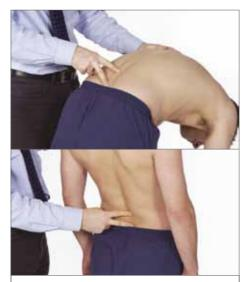

Figure 8. Assessing lumbar spine flexion. Place two or three fingers on the lumbar vertebrae. Your fingers should move apart on flexion and back together on extension.

be made describing the abnormalities – for a patient with wrist and knee swelling and associated loss of movement the recording might be as shown in Figure 9(b).

If you have been alerted to a musculoskeletal problem – by the screening questions, your examination or the spontaneous complaints of the patient – you will need to take a detailed history (as described above). You should also conduct a regional examination of relevant joints – this is described in the sections which follow.

# Performing a regional examination of the musculoskeletal system ('REMS')

Regional examination of the musculoskeletal system refers to the more detailed examination that should be carried out once an abnormality has been detected

(a)		Appearance	Movement		
	Gait	<b>\</b>			
	Arms	<b>/</b>			
	Legs				
	Spine	<b>/</b>			
(1.)					
(b)		Appearance	Movement		
	Gait	<b>/</b>			
	Arms	$\times$	$\times$		
	Legs	$\times$	$\times$		
	Spine	/			
	Swelling over dorsum of both wrists and knee effusions - early RA?				
	and knee effusions - early KA!				

Figure 9. Recording the findings from the GALS screening examination: (a) a normal result; (b) the results for a patient with wrist and knee swelling and associated loss of movement.

either through the history or through the screening examination (GALS). REMS involves the examination of a group of joints which are linked by function, and may require a detailed neurological and vascular examination.

REMS was born out of a desire to standardize examination of the musculoskeletal system, allowing for more systematic teaching and learning. It was developed through a national consensus process involving UK consultants in rheumatology, orthopaedics and care of the elderly and selected general practitioners. It led to an agreed set of 'core' skills (see Appendix 2). It is important to note, however, that a number of other specific tests may be used by musculoskeletal practitioners as an adjunct to the REMS examination.

A paediatric REMS (pREMS) has also been developed (see page 4 for further details).

There are five key stages which need to be completed during an examination of the joints in any part of the body:

- Introduce yourself.
- Look at the joint(s).
- Feel the joint(s).
- Move the joint(s).
- Assess the function of the joint(s).

#### Introduction

It is important to introduce yourself, explain to the patient what you are going to do, gain verbal consent to examine, and ask the patient to let you know if you cause them any pain or discomfort at any time. In all cases it is important to make the patient feel comfortable about being examined. A good musculoskeletal examination relies on patient cooperation, in order for them to relax their muscles, if important clinical signs are not to be missed.

#### Look

The examination should always start with a visual inspection of the exposed area at rest. Compare one side with the other, checking for symmetry. You should look specifically for skin changes, muscle bulk, and swelling in and around the joint. Look also for deformity in terms of alignment and posture of the joint.

#### Feel

Using the back of your hand, feel for skin temperature across the joint line and at relevant neighbouring sites. Any swellings should be assessed for fluctuance and mobility. The hard bony swellings of osteoarthritis should be distinguished from the soft, rubbery swellings of inflammatory joint disease. Tenderness is an important clinical sign to elicit – both

in and around the joint. Identifying inflammation of a joint (synovitis) relies on detecting the triad of **warmth**, **swelling** and **tenderness**.

#### Move

The full range of movement of the joint should be assessed. Compare one side with the other. As a general rule both active movements (where the patient moves the joint themselves) and passive movements (where the examiner moves the joint) should be performed. If there is a loss of active movement, but passive movement is unaffected, this may suggest a problem with the muscles, tendons or nerves rather than in the joints, or it may be an effect of pain in the joints. In certain instances joints may move further than expected – this is called hypermobility.

It is important to elicit a loss of full flexion or a loss of full extension as either may affect function. A loss of movement should be recorded as mild, moderate or severe. The quality of movement should be recorded, with reference to abnormalities such as increased muscle tone or the presence of crepitus.

#### **Function**

It is important to make a functional assessment of the joint – for example, in the case of limited elbow flexion, does this make it difficult for the patient to bring their hands to their mouth? In the case of the lower limbs, function mainly involves gait and the patient's ability to get out of a chair.

For the purposes of this handbook (and the accompanying DVD) the REMS examination has been divided into seven areas, each of which is described in detail below. However, it should be remembered that this is an artificial division and that one group of joints may need to be examined in conjunction with another group (e.g. the shoulder and cervical spine).

#### **Examination of the hand and wrist**

This should normally take place with the patient's hands resting on a pillow as it can be painful for patients with elbow or shoulder problems to hold their hands up for long.

#### Look

With the patient's hands palms down:

- Look at the posture and for obvious swelling, deformity, muscle wasting and scars.
- Look at the skin for thinning and bruising (signs of long-term steroid use) or rashes.
- Look at the nails for psoriatic changes such as pitting or onycholysis (see Figure 10), and evidence of nailfold vasculitis.
- Decide whether the changes are symmetrical or asymmetrical.
- Do the changes mainly involve the small joints – PIPs and DIPs, MCPs, or the wrists?

Ask the patient to turn their hands over:

 Does the patient have problems with this due to radioulnar joint involvement?

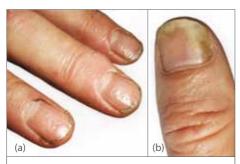

Figure 10. Fingernails affected by psoriasis: (a) pitting; (b) onycholysis

With the patient's hands palms up:

 Look again for muscle wasting – if present, is it in both the thenar and hypothenar eminences? If it is only in the thenar eminence, then perhaps the patient has carpal tunnel syndrome. Look for signs of palmar erythema. Look at the wrist for a carpal tunnel release scar.

#### Feel

With the patient's hands palms up:

- · Feel for peripheral pulses.
- Feel for bulk of the thenar and hypothenar eminences and for tendon thickening.
- Assess median and ulnar nerve sensation by gently touching over both the thenar and hypothenar eminences, and the index and little fingers respectively – is sensation normal and equal?

Ask the patient to turn their hands back over, so their palms are face down:

- Assess radial nerve sensation by light touch over the thumb and index finger web space.
- Using the back of your hand, assess skin temperature at the patient's forearm, wrist and MCP joints. Are there differences?
- Gently squeeze across the row of MCP joints to assess for tenderness (watching the patient's face for signs of discomfort).
- Bimanually palpate any MCP joints and any PIP or DIP joints that appear swollen or painful. Is there evidence of active synovitis? (The joints will be warm, swollen and tender and may have a 'rubbery' feel, or you may even detect effusions).

- Are there hard, bony swellings? Check for squaring of the carpometacarpal (CMC) joint of the thumb and for Heberden's nodes on the DIPs. There may be evidence of previous synovitis (thickened, rubbery but non-tender joints).
- Compare one joint with another, or with your own, to decide whether the small joints are normal.
- Bimanually palpate the patient's wrists.
- Finally run your hand up the patient's arm along the ulnar border to the elbow. Feel and look for rheumatoid nodules or psoriatic plaques on the extensor surfaces.

#### Move

- Ask the patient to straighten their fingers fully (against gravity). If the patient is unable to do this it may be due to joint disease, extensor tendon rupture or neurological damage – this can be assessed by moving the fingers passively.
- Ask the patient to make a fist. If they
  have difficulty tucking the fingers into
  the palm, this may be an early sign of
  tendon or small joint involvement.
  Move the fingers passively to assess
  whether the problem is with the tendon or nerves, or in the joint.
- Assess wrist flexion and extension actively (e.g. by making the 'prayer' sign) and passively (see Figure 11).
- In patients where the history and examination suggest carpal tunnel syndrome perform *Phalen's test* (forced flexion of the wrists for 60 seconds) in a positive test this reproduces the patient's symptoms.
- Assess the median and ulnar nerves for power. This can be done by abduction of the thumb, and finger spread, respectively.

#### **Function**

- Ask the patient to grip your two fingers to assess power grip.
- Ask the patient to pinch your finger.
   This assesses pincer grip, which is very important functionally.

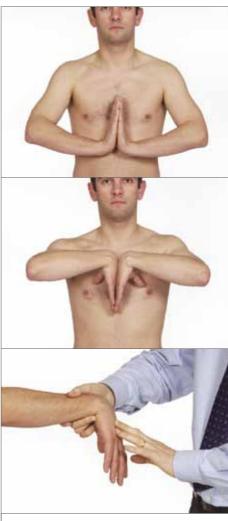

Figure 11. The 'prayer sign' assesses wrist flexion and extension. If the patient's history and examination suggest carpal tunnel syndrome, Phalen's test (forced flexion of the wrist for 60 seconds) may reproduce the patient's symptoms.

 Ask the patient to pick a small object such as a coin out of your hand or check their ability to undo buttons.
 This assesses pincer grip and function.

### **Examination of the elbow**

#### Look

- Look from the front for the carrying angle, and from the side for flexion deformity.
- Look for scars, rashes, muscle wasting, rheumatoid nodules, psoriatic plaques, and swellings such as olecranon bursitis.

#### Feel

- Using the back of your hand, feel the temperature across the joint and the forearm.
- Hold the forearm with one hand and, with the elbow flexed to 90°, palpate the elbow, feeling the head of the radius and the joint line with your thumb. If there is swelling, is it fluctuant? Synovitis is usually felt as a fullness between the olecranon and the lateral epicondyle.
- Palpate the medial and lateral epicondyles (for golfer's and tennis elbow respectively) and the olecranon process for tenderness and evidence of bursitis.

#### Move

- Does the elbow extend fully and flex fully? Assess both actively and passively, and compare one side with the other.
- Assess pronation and supination, both actively and passively, feeling for crepitus.

#### **Function**

 An important function of the elbow is to allow the hand to reach the mouth.
 Other functionally important movements (such as hands behind head) will have been assessed during the screening examination.

## **Examination of the shoulder**

#### Look

 With the shoulder fully exposed, inspect the patient from the front, from the side and from behind, checking for symmetry, posture, muscle wasting and scars.

#### Feel

- Assess the temperature over the front of the shoulder.
- Palpate the bony landmarks for tenderness, starting at the sternoclavicular joint, then the clavicle, acromioclavicular joint, acromion process and around the scapula.
- Palpate the joint line anterior and posterior.
- Palpate the muscle bulk of the supraspinatus, infraspinatus and deltoid muscles.

#### Move

- Ask the patient to put their hands behind their head to assess external rotation, and then behind their back to assess internal rotation, comparing one side with the other. If there is a restriction in the latter movement, describe how far the patient can reach
   – for example, to the lumbar, lower thoracic or mid-thoracic level.
- With the elbow flexed at 90° and tucked into the patient's side, assess external rotation of the shoulder. Loss of external rotation may indicate a frozen shoulder.
- Ask the patient to raise their arms behind them and to the front. Assess flexion and extension.

 Ask the patient to abduct the arm to assess for a painful arc (between 10° and 120°) (see Figure 12). Can you passively take the arm further? Be sure to assess abduction from behind the patient and observe scapular movement. Restricted glenohumeral movement can be compensated for by scapular/thoracic movements.

#### **Function**

 Function of the shoulder includes getting the hands behind the head and back. This is important in washing and grooming. If this has not been assessed during the screening examination it should be done now.

# Examination of the hip Look

- With the patient standing, assess for muscle wasting (gluteal muscle bulk in particular).
- With the patient lying flat and face up, observe the legs, comparing one side with the other – is there an obvious flexion deformity of the hip?

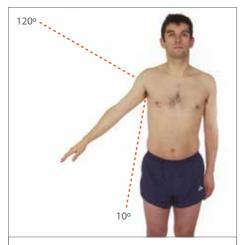

Figure 12. Abduction of the arm to assess for a painful arc

- If there is a suggestion of leg length disparity, assess true leg lengths using a tape measure. Measurements are taken from the anterior superior iliac crest to the medial malleolus of the ankle on the same side. Compare the measurements. In a fractured neck of femur the leg is shortened and externally rotated.
- Check for scars overlying the hip.

#### Feel

Palpate over the greater trochanter for tenderness.

#### Move

- With the knee flexed at 90°, assess full hip flexion, comparing one side with the other and watching the patient's face for signs of pain.
- Assess for a fixed flexion deformity of the hip by performing *Thomas' test*.
   Keep one hand under the patient's back to ensure that normal lumbar lordosis is removed. Fully flex one hip and observe the opposite leg (see Figure 13). If it lifts off the couch then there is a fixed flexion deformity in that hip. (As the pelvis is forced to tilt a normal hip would extend allowing the leg to remain on the couch.)
- With the hip and knee flexed at 90°, assess internal and external rotation of both hips. This is often limited in hip disease.
- Assess the hip and proximal (gluteal) muscle strength by performing the Trendelenberg test. This involves the patient alternately standing on each leg alone. In a negative test the pelvis remains level or even rises. In an abnormal test the pelvis will dip on the contralateral side. (See Figure 14.)

#### **Function**

 Ask the patient to walk – look for an antalgic or Trendelenberg gait. An antalgic gait simply means a painful gait, normally resulting in a limp. A Trendelenberg gait results from proximal muscle weakness and commonly results in a 'waddling' walk.

#### **Examination of the knee**

#### Look

- From the end of the couch and with the patient's legs straight, observe the knees, comparing one with the other, for symmetry and alignment.
- Is the posture of the knee normal?
   Look for valgus deformity where the leg below the knee is deviated laterally (knock-kneed) and for varus deformity where the leg below the knee is deviated medially (bow-legged).
- Check for a knee flexion deformity (distinguishing this from hip flexion deformity by examining hip movements as above).
- · Check for muscle wasting or scars.
- Look for redness suggesting inflammation or infection.
- · Look for obvious swelling.
- Check for a rash suggesting psoriasis.

NOTE: Popliteal swellings, varus and valgus deformities may be more apparent with the patient weight-bearing.

#### Feel

- Using the back of your hand, feel the skin temperature, starting with the mid-thigh and comparing it to the temperature over the knee. Compare one knee to the other.
- Palpate for tenderness along the borders of the patella.
- With the knee flexed to 90°, palpate for tenderness and swelling along the

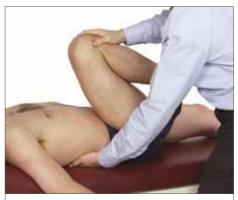

Figure 13. Thomas' test for fixed flexion deformity of the hip. Keep one hand under the patient's back to ensure that there is no lumbar lordosis. Fully flex one hip. If the opposite leg lifts off the couch there is a fixed flexion deformity. (As the pelvis tilts a normal hip would extend allowing the leg to remain on the couch.)

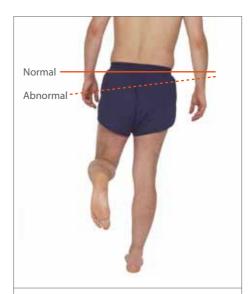

Figure 14. The Trendelenberg Test assesses hip and gluteal muscle strength. In a normal test the pelvis remains level. In an abnormal test the pelvis dips on the contralateral side.

- joint line from the femoral condyles to the inferior pole of the patella, then down the inferior patella tendon to the tibial tuberosity.
- Feel behind the knee for a popliteal (Baker's) cyst.
- Assess for an effusion by performing a patellar tap, as described for the screening examination (see Figure 7).
- If there is no obvious patellar tap, assess for a fluid bulge by cross fluctuation.
   Stroke the medial side of the knee upwards (towards the suprapatellar pouch) to empty the medial compartment of fluid, then stroke the lateral side downwards (distally) (see Figure 15). The medial side may refill, and produce a bulge of fluid indicating an effusion.

### Move

- Ask the patient to flex the knee as far as possible to assess active movement. Making sure the patient is fully relaxed, assess passive movement. This is done by placing one hand on the knee (feeling for crepitus) and flexing the knee as far as possible, noting the range of movement. Assess full flexion and extension of the knees, comparing one to the other.
- With the knee flexed to 90°, check the stability of the knee ligaments. Look initially from the side of the knee, checking for a posterior sag or stepback of the tibia, suggesting posterior cruciate ligament damage.
- Perform an anterior draw test. Place both hands round the upper tibia, with your thumbs over the tibial tuberosity and index fingers tucked under the hamstrings to make sure these are relaxed. Stabilize the lower tibia with your forearm and gently pull the upper tibia forward (see Figure 16).

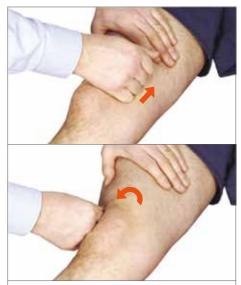

Figure 15. Cross fluctuation ('The Bulge Sign'). Stroke the medial side of the knee upwards towards the suprapatellar pouch. This empties the medial compartment of fluid. Then stroke the lateral side downwards (distally). The medial side may refill and produce a bulge of fluid, indicating the presence of an effusion.

In a relaxed, normal patient there is normally a small degree of movement. More significant movement suggests anterior cruciate ligament laxity.

Assess medial and lateral collateral ligament stability by flexing the knee to 15° and alternately stressing the joint line on each side. Place one hand on the opposite side of the joint line to that which you are testing, and apply force to the lower tibia (see Figure 17). This may be done with the leg on the couch or with the lower tibia supported on the examiner's pelvis.

#### **Function**

 Ask the patient to stand and then walk a few steps, looking again for a varus or valgus deformity (see Figure 18).

### **Examination of the foot and ankle**

#### Look

With the patient sitting on the couch, their feet overhanging the end of it:

- Observe the feet, comparing one with the other for symmetry.
- Look specifically at the forefoot for nail changes or skin rashes such as psoriasis.
- Look for alignment of the toes and evidence of hallux valgus of the big toe.
   Look for clawing of the toes, joint swelling and callus formation. If there is clawing of the toes, calluses above and below the MTP joints, pain and restriction of movement, then there is likely to be subluxation (partial dislocation) of the MTP joints.
- Look at the underside or plantar surface for callus formation.
- Look at the patient's footwear. Check for abnormal or asymmetrical wearing of the sole or upper, for evidence of poor fit or the presence of special insoles.

# With the patient weight-bearing:

- Look again at the forefoot for toe alignment
- Look at the midfoot for foot arch position (a dropped arch in a normal subject should resolve when standing on tip toes).
- From behind, look at the hindfoot for Achilles tendon thickening or swelling.
- Look for normal alignment of the hindfoot (see fig. 18). Disease of the ankle or subtalar joint may lead to a varus or valgus deformity.

#### Feel

- Assess the temperature over the forefoot, midfoot and ankle.
- Check for the presence of a peripheral pulse.

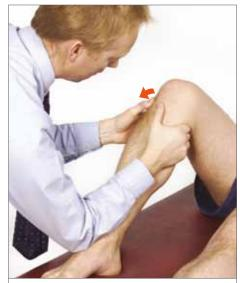

Figure 16. Anterior Draw Test. Place both hands around the upper tibia, with your thumbs over the tibial tuberosity and your index fingers tucked under the hamstrings to make sure these are relaxed. Stabilize the lower tibia with your forearm and gently pull the upper tibia forward. There should normally be a small degree of movement; more substantial movement suggests laxity of the anterior cruciate ligaments.

- Gently squeeze across the MTP joints, watching the patient's face for signs of discomfort.
- Palpate the midfoot, the ankle and subtalar joints for tenderness.

#### Move

- Assess, both actively and passively, movements of inversion and eversion at the subtalar joint, plus dorsi- and plantar flexion at the big toe and ankle joint.
- Movement of the mid-tarsal joints can also be performed by fixing the heel with one hand and, with the other

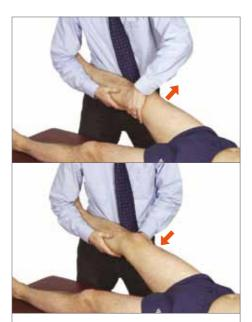

Figure 17. Assessing medial and lateral collateral ligament stability. With the patient's leg on the couch or supported on your pelvis, place one hand on the opposite side of the joint line to that which you are testing and alternately stress the joint line on each side by applying gentle force on the tibia.

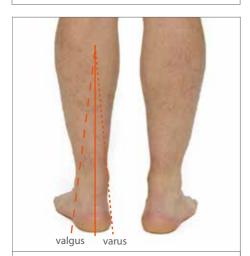

Figure 18. With the patient standing, assess for a varus or valgus deformity.

hand, passively inverting and everting the forefoot.

#### **Function**

 If not already done, assess the patient's gait, watching for the normal cycle of heel strike, stance, and toe-off.

## **Examination of the spine**

#### Look

- Observe the patient standing. Look initially from behind the patient for any obvious muscle wasting, asymmetry, or scoliosis of the spine.
- Look from the side for normal cervical lordosis, thoracic kyphosis, and lumbar lordosis.

#### Feel

- Feel down the spinal processes and over the sacroiliac joints for alignment and tenderness.
- Palpate the paraspinal muscles for tenderness.

#### Move

- Assess lumbar flexion and extension by placing two or three fingers over the lumbar spine. Ask the patient to bend to touch their toes. Your fingers should move apart during flexion and back together during extension (see Figure 8).
- Ask the patient to run each hand in turn down the outside of the adjacent leg to assess lateral flexion of the spine.
- Next, assess the cervical spine movements. Ask the patient to: tilt their head to each side, bringing the ear towards the adjacent shoulder (lateral flexion); turn their head to look over each shoulder (rotation); bring their chin towards their chest (flexion); and tilt their head backwards (extension).

- With the patient sitting on the edge of the couch to fix their pelvis and their arms crossed in front of them, assess thoracic rotation (with your hands on the patient's shoulders to guide the movement) (see Figure 19).
- With the patient lying as flat as possible, perform straight leg raising (see Figure 20). Dorsiflexion of the foot with the leg raised may exacerbate the pain from a nerve root entrapment or irritation such as that caused by a prolapsed intervertebral disc.
- Assess limb reflexes (upper and lower) and dorsiflexion of the big toe.

A brief neurovascular examination should be carried out including assessment of upper and lower limb reflexes, dorsiflexion of the big toe, and assessment of peripheral pulses. If there has been any indication from the history of a relevant abnormality, a full neurological and vascular assessment – including sensation, tone and power – should also be made.

# Recording the findings from the regional examination

The positive and significant negative findings of the REMS examination are usually documented longhand in the notes. If no abnormality is found then 'REMS normal' is sufficient. You may find it helpful to document joint involvement on a homunculus such as the one shown in Figure 21. The total number of tender and swollen joints can be used for calculating disease activity scores – these are useful in monitoring disease severity and response to treatment over time.

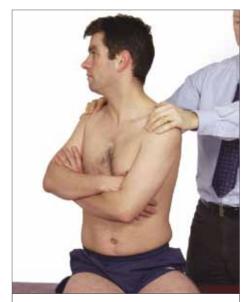

Figure 19. With the patient seated on the couch to fix the pelvis, assess thoracic rotation.

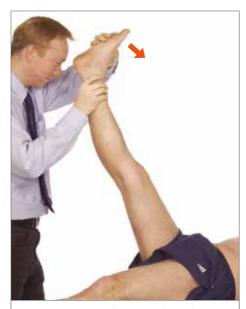

Figure 20. Dorsiflexion of the foot with the leg straight and raised may exacerbate pain from a nerve root entrapment or prolapsed disc.

Figure 21. Printed homunculus for annotation

# **Investigations**

There are three main types of investigations: imaging of bones and joints, blood tests, and synovial fluid analysis.

# Imaging of bones and joints

A plain x-ray of the affected joint is one of the most useful investigations. Changes that occur on plain x-ray can be characteristic of specific musculoskeletal diseases such as rheumatoid arthritis, osteoarthritis and gout (see Figure 22). Most changes occur over a prolonged period of time and x-rays can therefore provide a useful historical record. Ultrasound is becoming increasingly widely used, particularly in identifying early joint inflammation (see Figure 23). Other investigations including magnetic resonance imaging (MRI), computerized tomography (CT) scanning, isotope bone scans and dual-energy x-ray absorptiometry (DEXA) scans (for osteoporosis) all have an important role.

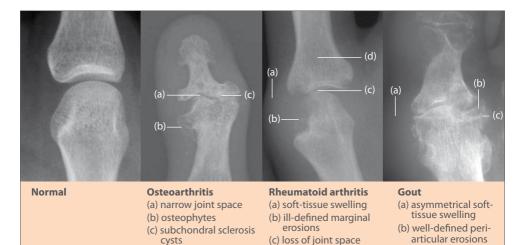

Figure 22. Diagrammatic representation of x-ray changes seen in chronic rheumatic diseases

cysts

(d) periarticular osteoporosis

(c) bony 'hooks'

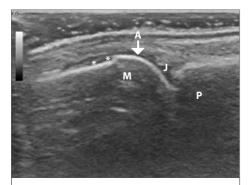

Figure 23. Ultrasound image of a normal metacarpophalangeal joint.
M=metacarpal head, P=proximal phalanx,
A= articular cartilage, J= joint space,
\*\*= synovial joint recess

### **Blood tests**

Blood tests can be useful in indicating the degree of inflammation and in monitoring response to therapy. The erythrocyte sedimentation rate (ESR) is one of the best-known inflammatory markers and indicates what has been happening over the last few days or longer. It is non-specific and influenced by many things including anaemia. C-reactive protein responds more rapidly to changes in inflammation – normally within days.

A specific biochemical test which may be useful is for serum uric acid, which may be raised in gout, although it may be unreliable during an acute episode.

Many of the inflammatory arthropathies are associated with increased titres of a number of autoantibodies, although their significance is not always clear. Tests for rheumatoid factor, and the more recently used anti-CCP (cyclic citrullinated peptide) antibody test, for example, are both often strongly positive

in patients with rheumatoid arthritis. However, rheumatoid factor may also be positive in other disease states and in the elderly, and is therefore not highly specific. It is also important to consider infection as a cause of an arthropathy, particularly in the case of a single joint – blood cultures for infection should be taken even if there is no fever

# Synovial fluid analysis

Obtaining a sample of synovial fluid for analysis is an important skill to learn, and is vital to perform in order to exclude infection of a joint. Synovial fluid should be sent for culture and gram staining. If gout or other crystals are considered as a cause of the problem, the fluid is examined for crystals under a polarizing light microscope.

# **Conclusion**

This handbook, together with the accompanying DVD, has documented the core skills of musculoskeletal examination and history taking. However, the importance of guided clinical teaching cannot be overemphasized, and it is only through real-life clinical practice that competence and confidence in musculoskeletal clinical examination can be achieved.

We hope that you will find the handbook and DVD valuable for reference and revision, but Arthritis Research UK is always delighted to receive feedback on its publications, and we would be very grateful if you would take the time to complete and return the response form at the back of the booklet, or write to the address shown with your comments.

# **Appendix 1: Revision checklists**

For full descriptions of the examination procedures please refer to the relevant sections of the text.

## **History Taking**

#### **Current symptoms**

- Pain
- Stiffness
- Swelling
- · Pattern of joint involvement

#### **Evolution**

- Acute or chronic?
- Associated events
- Response to treatment

### Involvement of other systems

- Skin, eye, lung or kidney symptoms?
- Malaise, weight loss, fevers, night sweats?

# Impact on patient's lifestyle

- · Patient's needs/aspirations
- · Ability to adapt to functional loss

# **Screening Questions**

- 'Do you have any pain or stiffness in your muscles, joints or back?'
- 'Can you dress yourself completely without any difficulty?'
- 'Can you walk up and down stairs without any difficulty?'

# 'GALS' Screening Examination

#### Gait

- Observe gait
- Observe patient in anatomical position

#### Arms

- Observe movement hands behind head
- Observe backs of hands and wrists
- Observe palms
- Assess power grip and grip strength
- · Assess fine precision pinch
- Squeeze MCPJs

### Legs

- Assess full flexion and extension
- Assess internal rotation of hips
- · Perform patellar tap
- Inspect feet
- Squeeze MTPJs

# Spine

- Inspect spine
- Assess lateral flexion of neck
- Assess lumbar spine movement

# 'REMS' General Principles

#### Introduction

- Introduce yourself
- Gain verbal consent to examine

#### Look for:

- Scars
- Swellings
- Rashes
- Muscle wasting

#### Feel for:

Temperature

- Swellings
- Tenderness

#### Move

- Full range of movement active and passive
- Restriction mild, moderate or severe?

#### **Function**

Functional assessment of joint

#### **Examination of the hand and wrist**

- Introduce yourself/gain consent to examine
- Inspect hands (palms and backs) for muscle wasting, skin and nail changes
- Check wrist for carpal tunnel release
- Feel for radial pulse, tendon thickening and bulk of thenar and hypothenar eminences
- Assess median, ulnar and radial nerve sensation
- Assess skin temperature
- Squeeze MCPJs

- Bimanually palpate swollen or painful joints, including wrists
- Look and feel along ulnar border
- Assess full finger extension and full finger tuck
- Assess wrist flexion and extension

   active and passive
- Assess median and ulnar nerve power
- Assess function: grip and pinch, picking up small object
- Perform Phalen's test (if suggestion of carpal tunnel syndrome)

#### **Examination of the elbow**

- Introduce yourself/gain consent to examine
- Look for scars, swellings or rashes
- Assess skin temperature
- Palpate over head of radius, joint line, medial and lateral epicondyles
- Assess full flexion and extension, pronation and supination – actively and passively
- Assess function e.g. hand to nose or mouth

#### **Examination of the shoulder**

- Introduce yourself/gain consent to examine
- Inspect shoulders from in front, from the side and from behind
- · Assess skin temperature
- Palpate bony landmarks and surrounding muscles
- Assess movement and function: hands behind head, hands behind back
- Assess (actively and passively) external rotation, flexion, extension and abduction
- · Observe scapular movement

# **Examination of the hip**

 Introduce yourself/gain consent to examine

With the patient lying on couch:

- Look for flexion deformity and leg length disparity
- · Check for scars
- Feel the greater trochanter for tenderness

- Assess full hip flexion, internal and external rotation
- · Perform Thomas' test

With the patient standing:

- · Look for gluteal muscle bulk
- Perform the Trendelenberg test
- Assess the patient's gait

#### Examination of the knee

 Introduce yourself/gain consent to examine

With the patient lying on couch:

- Look from the end of the couch for varus/valgus deformity, muscle wasting, scars and swellings
- Look from the side for fixed flexion deformity
- Assess skin temperature
- With the knee slightly flexed palpate the joint line and the borders of the patella

- Feel the popliteal fossa
- Perform a patellar tap and cross fluctuation (bulge sign)
- Assess full flexion and extension (actively and passively)
- Assess stability of knee ligaments

   medial and lateral collateral and perform anterior draw test

With the patient standing:

- Look again for varus/valgus deformity and popliteal swellings
- · Assess the patient's gait

#### Examination of the foot and ankle

 Introduce yourself/gain consent to examine

# With the patient lying on couch:

- Look at dorsal and plantar surfaces of the foot
- Assess skin temperature
- · Palpate for peripheral pulses
- Squeeze the MTPJs
- Palpate the midfoot, ankle joint line and subtalar joint
- Assess movement (actively and passively) at the subtalar joint

- (inversion and eversion), the big toe (dorsi- and plantar flexion), the ankle joint (dorsi- and plantar flexion) and mid-tarsal joints (passive rotation)
- Look at the patient's footwear

### With the patient standing:

- Look at the forefoot, midfoot (foot arch) and the hindfoot
- Assess the gait cycle (heel strike, stance, toe-off)

### **Examination of the spine**

 Introduce yourself/gain consent to examine

#### With the patient standing:

- Inspect from the side and from behind
- Palpate the spinal processes and paraspinal muscles
- Assess movement: lumbar flexion and extension and lateral flexion;

cervical flexion, extension, rotation and lateral flexion

### With the patient sitting on couch:

Assess thoracic rotation

# With the patient lying on couch:

- Perform straight leg raising and dorsiflexion of the big toe
- Assess limb reflexes

# Appendix 2: The core set of regional musculoskeletal examination skills appropriate for a medical student at the point of qualification (Coady et al 2004)

A student at the point of qualification should be able to:

- detect the difference between bony and soft tissue swelling
- 2. elicit tenderness around a joint
- 3. elicit temperature around a joint
- 4. detect synovitis
- 5. understand the difference between active and passive movements
- 6. perform passive and active movements at all relevant joints
- 7. detect a loss of full extension and a loss of full flexion
- 8. assess gait
- 9. correctly use the terms 'varus' and 'valgus'
- assess limb reflexes routinely when examining the spine and in other relevant circumstances
- 11. have an understanding of the term 'subluxation'
- 12. where appropriate, examine neurological and vascular systems when assessing a problematic joint (check for intact sensation and peripheral pulses)
- 13. assess leg length with a tape measure when assessing for a real leg length discrepancy
- make a qualitative assessment of movement (not joint end feel but features such as cog-wheeling)
- 15. assess the median and ulnar nerves
- be able to localize tenderness within the joints of the hand (palpate each small joint of the hand if necessary)
- 17. assess power grip

- 18. assess pincer grip in the hand
- 19. make a functional assessment of the hand such as holding a cup
- 20. correctly use the term 'Heberden's nodes'
- 21. be able to perform Phalen's test
- 22. detect a painful arc and frozen shoulder
- 23. make a functional assessment of the shoulder (can the patient put their hands behind their head and back?)
- 24. perform external/internal rotation of the shoulder with the elbow flexed to 90° and held in against the patient's side
- 25. examine a patient's shoulder from behind for scapular movement
- 26. assess the acromoclavicular joint (by palpation alone)
- 27. palpate for tenderness over the epicondyles of the elbow
- 28. palpate for tenderness over the greater trochanter of the hip
- 29. perform internal and external rotation of the hip with it flexed to 90°
- 30. perform Trendelenberg test
- 31. perform Thomas' test
- 32. detect an effusion at the knee
- 33. perform a patellar tap
- 34. demonstrate cross-fluctuation or the bulge sign when looking for a knee effusion
- 35. test for collateral ligament stability in the knee
- 36. use the anterior draw test to assess anterior cruciate ligament stability in the knee

- 37. examine the soles of a patient's feet
- 38. recognize hallux valgus, claw and hammer toes
- 39. assess a patient's feet with them standing
- 40. assess for flat feet (including the patient standing on tip toes)
- 41. recognize hindfoot/heel pathologies
- 42. assess plantar and dorsiflexion of the ankle
- 43. assess movements of inversion and eversion of the foot
- 44. assess the subtalar joint
- 45. perform a lateral squeeze across the metatarsophalangeal joints
- 46. assess flexion/extension of the big toe
- 47. examine a patient's footwear

- 48. palpate the spinal processes
- 49. assess lateral and forward flexion of the lumbar spine (using fingers not tape measure)
- 50. assess thoracic rotation with the patient sitting

# **Bibliography**

Doherty M, Dacre J, Dieppe P, Snaith M. The 'GALS' locomotor screen. Annals of the Rheumatic Diseases 1992;51(10):1165-9.

Coady D, Walker D, Kay L. Regional examination of the musculoskeletal system (REMS): a core set of clinical skills for medical students. Rheumatology 2004:43(5):633-9.

This handbook and the accompanying DVD have been produced as a result of an Arthritis Research UK Educational Research Fellowship. For details of all the research grants and fellowships available please visit the website: www.arthritisresearchuk.org

For further copies of the DVD (stock code 3964), or to receive a full list of Arthritis Research UK's other educational resources, please contact:

Arthritis Research UK, PO Box 5050, Sherwood Park, Annesley, Nottingham NG15 0DL Email: info@arthritisresearchuk.org

Phone: 0800 389 6692





Please return this page to:

3321/STUD/11-2

# **Response form**

Thank

you for

your help

We would value your opinion on this handbook and the accompanying DVD. (Please tick the appropriate box.)
Have you found them:  Useful?  Easy to understand?  Well illustrated?
Do they contradict any teaching that you have received?
What do you like most about the Handbook/DVD?
What do you like least about the Handbook/DVD?
Other specific comments/suggestions
Your profession/area of study
Academic institution
How many weeks of teaching do you expect to receive in:
rheumatology/musculoskeletal?
orthopaedics?
Do you use any other Arthritis Research UK educational resources? (Please tick all resources used.)  Website www.arthritisresearchuk.org  JointZone website www.jointzone.org.uk  Collected Reports on the Rheumatic Diseases  Patient information booklets/leaflets  pGALS DVD
Would you like to receive further information on Arthritis Research UK funding opportunities relevant to your profession/studies?  *If yes, please provide your name and email address below:

Arthritis Research UK, Copeman House, St Mary's Court, Chesterfield S41 7TD







rthritis Research UK **Topical** Reviews An overview of

#### The Bone and Joint Decade: working together to make musculoskeletal conditions a public health priority

Chair, International Coordinating Council, Bone and Joint Decade 2010–2020 Duke of Comwall Department of Rheumatology, Royal Comwall Hospital, Truro

- all countries and cultures
- Worldwide, they are the commonest cause of long-term pain and physical disability, and have a major impact on quality of life
- These chronic conditions are not given the public health priority afforded to high-mortality conditions such as cancer and infectious diseases. As a result there is enormous unmet need and avoidable disability
- The Bone and Joint Decade is a global alliance which aims to increase awarene and influence policy around musculo-skeletal conditions

Musculosialetal conditions are common in all countries and cultures. They include joint diseases, and individual point diseases, and implicing Jaint problems, and individual point and individual point diseases, and implicing Jaint problems, quences of injuries and trauma. They after handreds or infliences of people around the world. They are salitly, of which they are the commonent cause askills, or which they are the commonent flow and the problems of the p

enormous unmet need and avoidable disability. The Bone and Joint Decade (BJD) is a global alliance promoting muculookedetal health. It brings together professional, scientific and patient organisations from all countries relevant to all conditions that affect musculookedetal health. It has come together because of the lack of recognistion of the importance of musculookedetal health and of the needs of people with musculookedetal conditions. Extensing the second with musculookedetal conditions. Extensing the second

Providing answers today and tomorrow

rthritis Research UK

Practical advice for GPs on management of rheumatic disease

# **Hands On**

Reports on the Rheumatic Diseases | Series 6 | Summer 2012 | Hands On No 12

# Sport and exercise medicine

Introduction

Phylical activity and musculosiderial problems are closely intertwined, and both are significant. Phylical activity is more intertwined, and both are significant intertwined in the leading public health problems in the UK and musculosiderial problems have historially cerefitatived for group of the UK. The majority of bissues relating to these two domains can be appropriately immanged experience of the problems of

ideally placet to assist.

Patients commonly present to general practice with musculoseletal problems, and only a small comber need investigations or onward referral to secondary care. In addition many patients with musculoseletal problems will see alled health perfessionals at some point: these include physiotherapists and polarists both within and exhibit portions at some point. these include physiotherapists and polarists both within and of hipportation with the NHS but whom some services are now choosing to employ on a sessional basis.

Providing answers today and tomorrow

# Other resources we offer

In addition to this guide, Arthritis Research UK offers a range of other resources for students and healthcare professionals. These include our Reports on Rheumatic Diseases, Hands On and Topical Reviews, DVDs including pGALS (paediatric Gait, Arms, Legs, Spine), the JointZone website **www.jointzone.org.uk**, and our Collected Reports volumes. Please visit our website **www.arthritisresearchuk.org** and follow the links.

# **Funding opportunities**

(for further details, visit our website www.arthritisresearchuk.org or return the form overleaf to the address shown)

# For medical students:

**Student electives** – provide the opportunity and the funding for medical students to take part in an overseas elective relevant to rheumatology/musculoskeletal medicine.

Medical student prize – offered each year in each UK medical school. In addition to the prize money, winners receive a certificate and silver medal, and three national winners are also given funding to attend the BSR annual conference.

**Summer studentships** – provide a stipend to allow medical students to take part in supervised biomedical and/or clinical research projects in musculoskeletal disease. The research would normally be linked to a larger project but would have specific objectives which are achievable within the 8-week studentship.

# For nurses and allied health professionals:

**Training fellowships** – offered to nurses and allied health professionals committed to the care of patients with musculoskeletal diseases to undertake training or research at a UK institution leading to a PhD or other higher degree.

**Training bursaries** – provide funding for research, practical experience, and formal education in rheumatology. Funding is offered towards the costs of attending either:

- a short training/diploma course or modules from a taught MSc programme in the UK
- a full MSc course or taught/professional doctorate in the UK

**Educational travel awards** – offered to nurses or allied health professionals either:

- towards the costs of attending a national or international meeting in order to present a paper or poster, chair a session or lead a discussion, or
- to enable nurses or allied health professionals to visit wards/units in their specialty for the purpose of studying other methods of care of patients with arthritis and related musculoskeletal diseases.

**Nursing and AHP prizes** – offered each year in association with BHPR and other specialist rheumatology AHP groups. In addition to the prize money, winners receive a silver medal and certificate in recognition of their achievement.

# Arthritis Research UK is the charity leading the fight against arthritis.

We're working to take the pain away for sufferers of all forms of arthritis and helping people to remain active. We do this by funding high class research, providing information and campaigning.

This guide is made available free of charge because of donations we receive. Can you help support our work?



Visit www.arthritisresearchuk.org/events.aspx to find out more about our fundraising events.



Copeman House, St Mary's Court St Mary's Gate, Chesterfield Derbyshire S41 7TD

Tel 0300 790 0400 Fax 01246 558007 Email info@arthritisresearchuk.org www.arthritisresearchuk.org

Registered Charity England and Wales no. 207711, Scotland no. SC041156

